

CLASS TEST 4TH YEAR MBBS

TOTAL MARKS: 50

TIME ALLOWED: 30 min

26



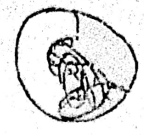

3

ATTEMPT ALL THE QUESTIONS. EACH QUESTION CARRIES EQUAL MARKS

Foreign B
air

1. A 3 year child playing with toys suddenly developed dyspnea was brought by his parents to ENT emergency. On auscultation of chest there was decreased air entry on right side.
 What is your diagnosis? 2
 How will you manage this case? 8
2. A 25-year lady immediately after thyroidectomy got dyspnea. On examination of throat both vocal cords were immobile.
 What is your diagnosis? Bilat. recurrent laryngeal paralysis 2
 How will you manage this case? 8
3. A 20 year lady complaining of recurrent attacks of pain and swelling of submandibular region, especially immediately after meals for last 6 months. On examination there was non-tender swelling in submandibular region.
 What is your diagnosis? Siallectasis - 3
 How will you investigate this case? ① Sialography ② CT scan ③ X-ray ④ MRI
4. A 40 year old lady came in OPD with complaint of dysphagia for last 4 months. On investigation, her Hb was 8g/dl and TIBC was raised. The palpation of neck was unremarkable.
 What is the most probable diagnosis? 2
 How will you investigate this case? 4
 How will you treat this case? 4
5. Write short note on
 Post-operative care of tracheostomy 5
 5 Differences between acute epiglottitis and croup 5

Plummer
vinson's
syndrome